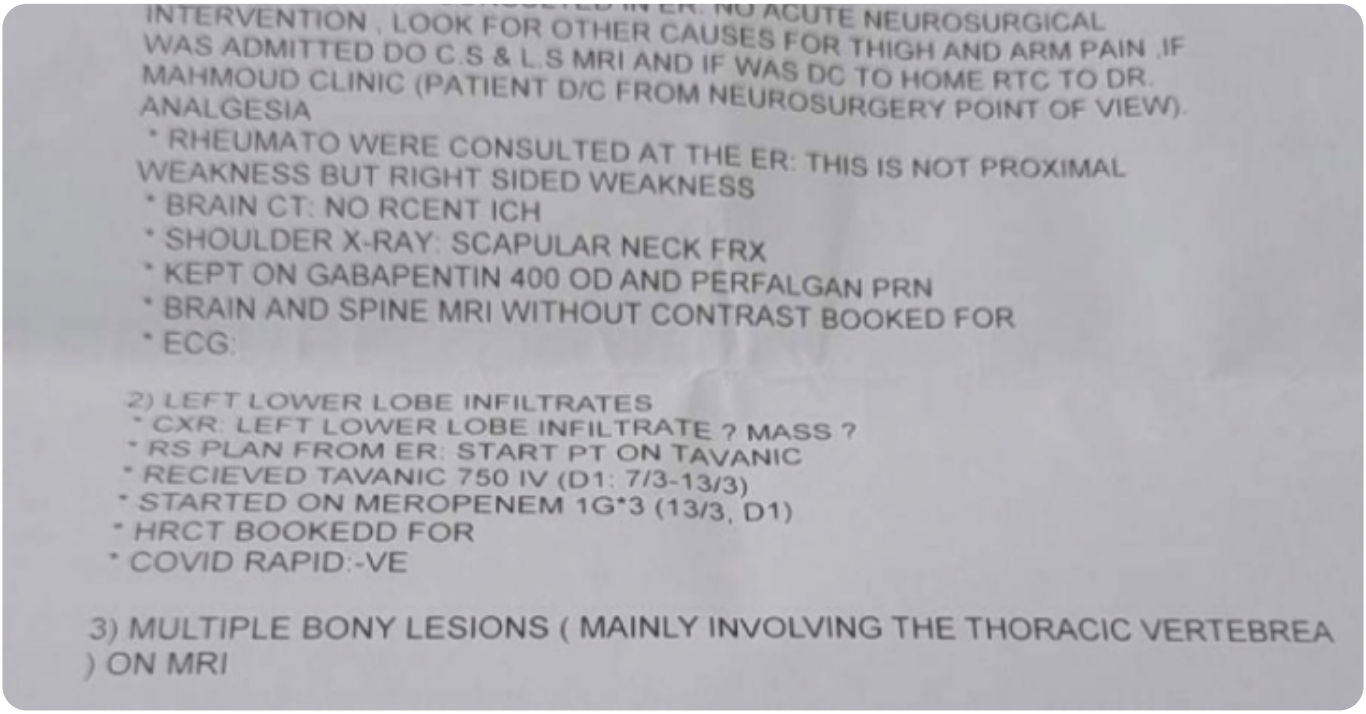

INTERVENTION , LOOK FOR OTHER CAUSES FOR THIGH AND ARM PAIN ,IF
WAS ADMITTED DO C.S & L.S MRI AND IF WAS DC TO HOME RTC TO DR.
MAHMOUD CLINIC (PATIENT D/C FROM NEUROSURGERY POINT OF VIEW).
ANALGESIA
* RHEUMATO WERE CONSULTED AT THE ER: THIS IS NOT PROXIMAL
WEAKNESS BUT RIGHT SIDED WEAKNESS
* BRAIN CT: NO RCENT ICH
* SHOULDER X-RAY: SCAPULAR NECK FRX
* KEPT ON GABAPENTIN 400 OD AND PERFALGAN PRN
* BRAIN AND SPINE MRI WITHOUT CONTRAST BOOKED FOR
* ECG:

2) LEFT LOWER LOBE INFILTRATES
* CXR: LEFT LOWER LOBE INFILTRATE ? MASS ?
* RS PLAN FROM ER: START PT ON TAVANIC
* RECIEVED TAVANIC 750 IV (D1: 7/3-13/3)
* STARTED ON MEROPENEM 1G*3 (13/3, D1)
* HRCT BOOKEDD FOR
* COVID RAPID:-VE

3) MULTIPLE BONY LESIONS ( MAINLY INVOLVING THE THORACIC VERTEBREA
) ON MRI

# Oma helpen genezen van uitgezaaide kanker

my grandmother. she has had uterine cancer and this has started to sow all over her body

Doneer op de inzamelingsactie

## Scan en Doneer

Richt de camera van je telefoon op de QR-code.

Of ga naar

**steunactie.nl/nl/-19457**

Actie georganiseerd door

**Sh Khmayes**